Ghrelin's Effects on the Bursa and Cecal Tonsils of Chickens Infected with an Attenuated Infectious Bursal Disease Virus Strain

Begums Kola*

Department of Geophysical Engineering, University of Ankara, Turkey



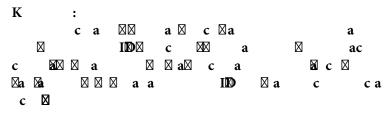

R a D c

e histopathological analysis of the bursa of Fabricius and cecal tonsils revealed signicant dierences between the ghrelin-treated group