

Image Article

Open Access

Imaging on: Musculoskeletal Infection

Sidra Gupta*

Department of Health Science and Radiology, University of Botswana, Botswana

I age A ce

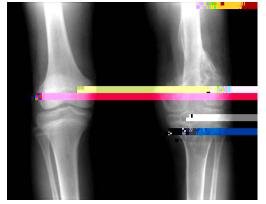

Figure 1: MRI of Musculoskeletal Infection.



- Hogan JI, Hurtado RM, Nelson SB (2017) Mycobacterial Musculoskeletal Infections. Infect Dis Clin North Am 31: 369-382.
- Ranson M (2009) Imaging of pediatric musculoskeletal infection. Semin Musculoskelet Radiol 13: 277-299.

*Corresponding author: Sidra Gupta, Department of Health Science and Radiology, University of Botswana, Botswana, E-mail: gupta_s@yahoo.com

Received: 03-Aug-2022, Manuscript No. roa-22-73769; Editor assigned: 05-Aug-2022, PreQC No. roa-22-73769 (PQ); Reviewed: 19-Aug-2022, QC No. roa-22-73769; Revised: 23-Aug-2022, Manuscript No. roa-22-73769 (R); Published: 30-Aug-2022, DOI: 10.4172/2167-7964.1000399

Citation: Gupta S (2022) Imaging on: Musculoskeletal Infection. OMICS J Radiol 11: 399.

Copyright: © 2022 Gupta S. This is an open-access article distributed under the terms of the Creative Commons Attribution License, which permits unrestricted use, distribution, and reproduction in any medium, provided the original author and source are credited.